bourgeon du goût



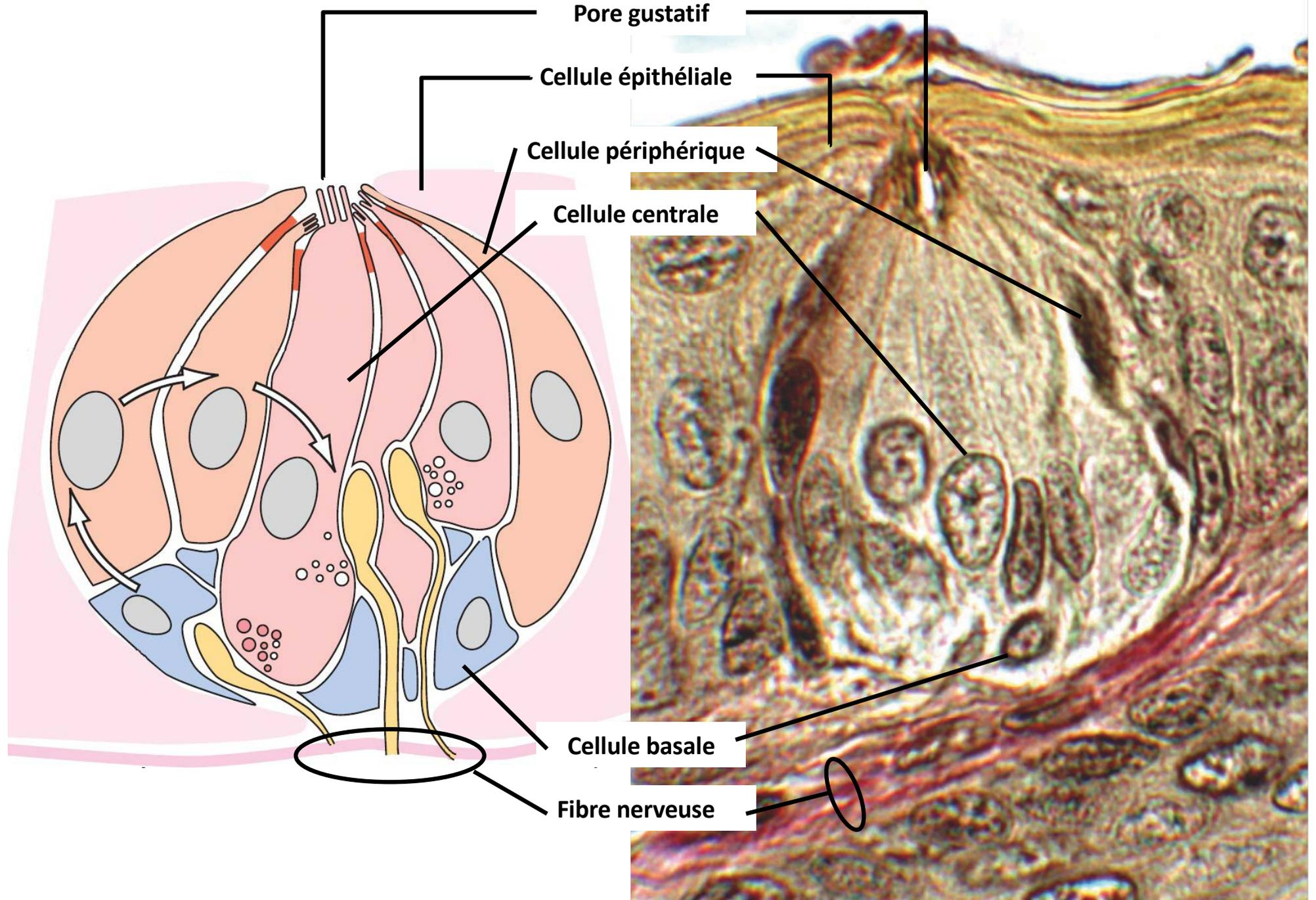

micro-ganglion parasympathique appartenant au plexus de Meissner







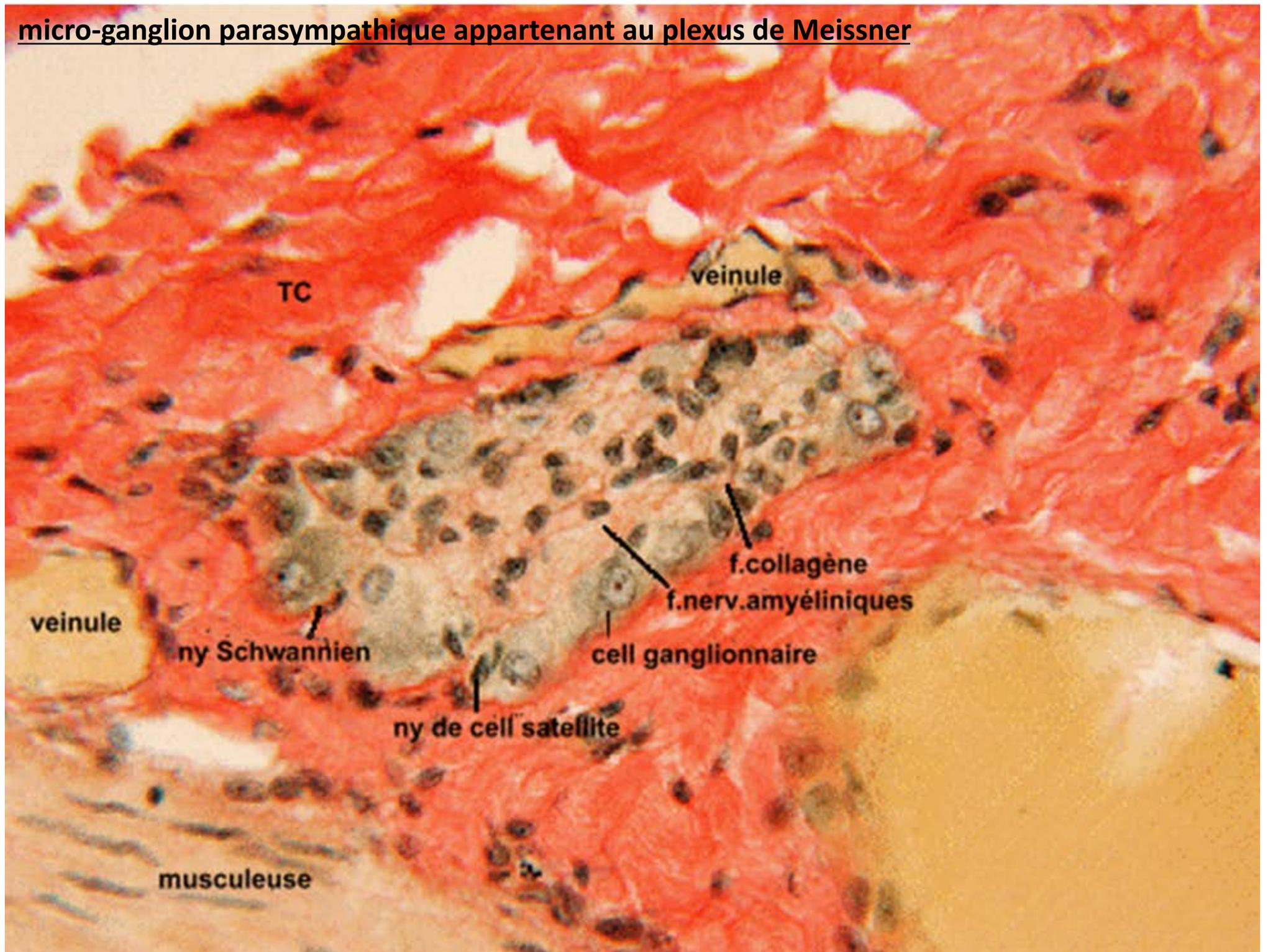

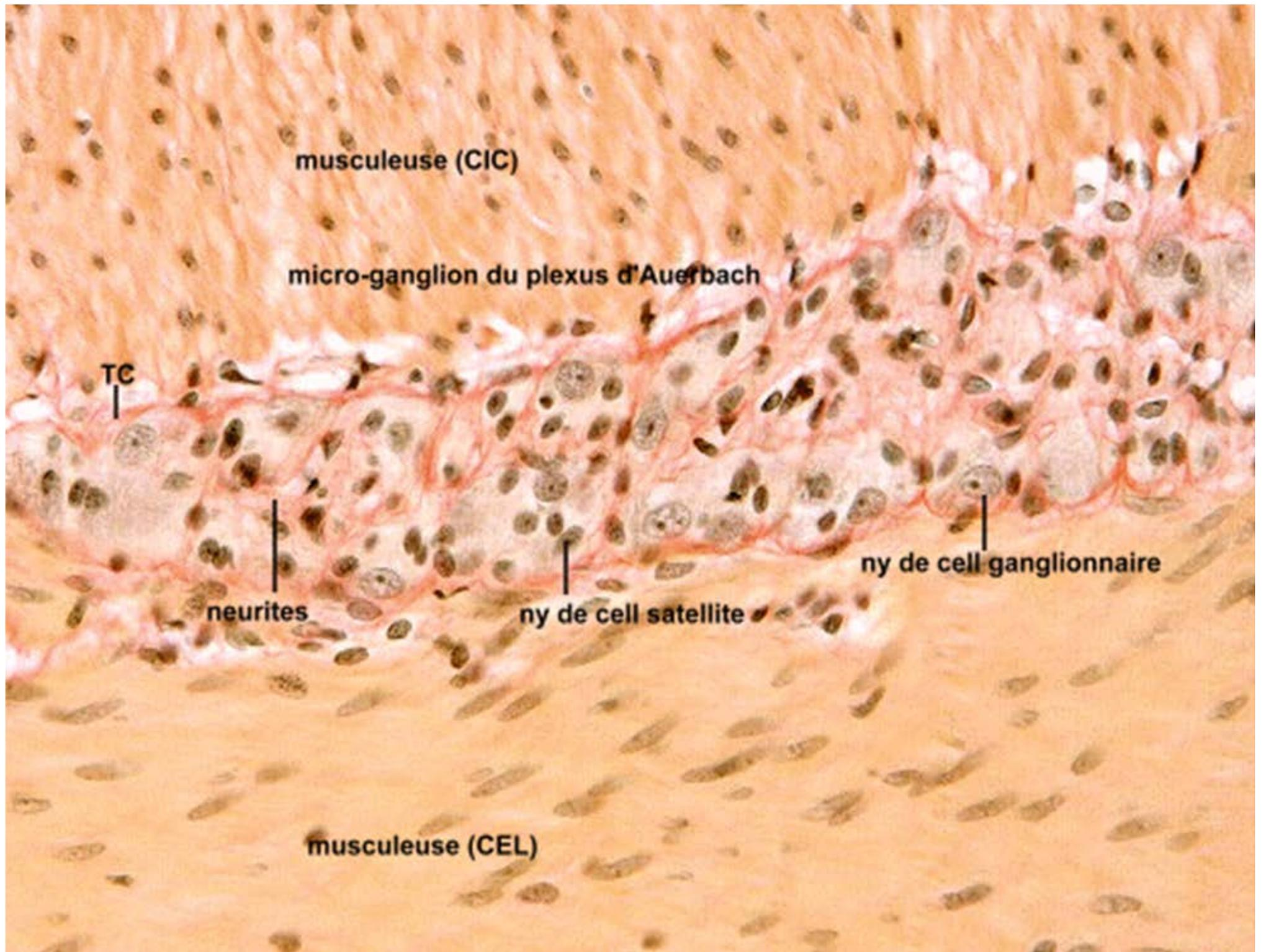

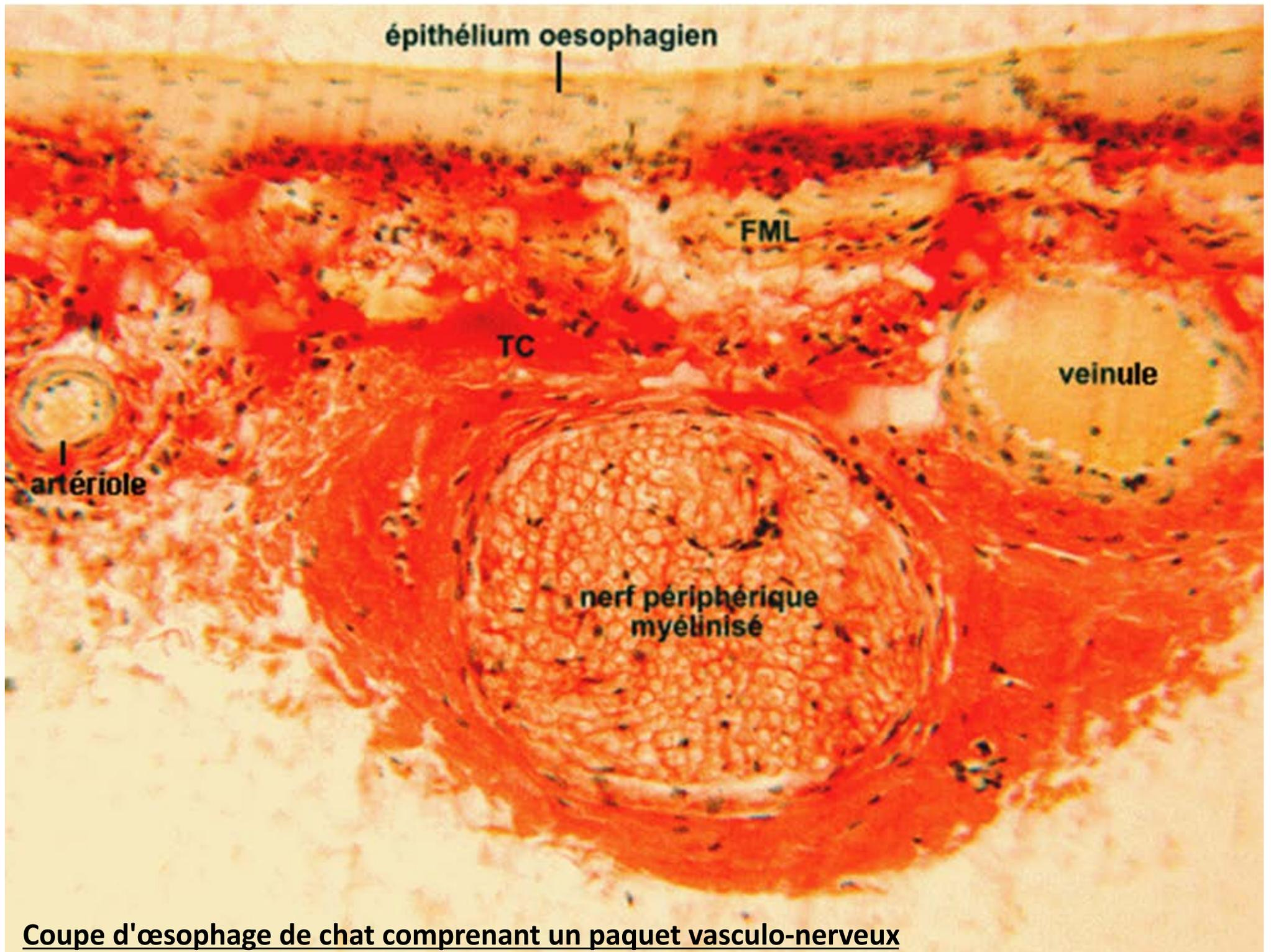

Coupe d'œsophage de chat comprenant un paquet vasculo-nerveux

nerf en coupe transversale

